Accuracy, safety, and diagnostic prediction of percutaneous renal mass biopsy and subsequent changes in treatment

Songmao Chen¹, Yuandong Chen², Jianwei Li³, Qingguo Zu¹, Zesong Yang¹, Minxiong Hu¹, Liefu Ye¹

Videosurgery Miniinv 2024; 19 (1): 113–121 DOI: https://doi.org/10.5114/wiitm.2024.135411

Abstract

Introduction: The incidence of renal tumours is increasing annually, and imaging alone cannot meet the diagnostic needs.

Aim: This single-centre study aimed to evaluate the predictors of diagnostic imaging-guided percutaneous renal mass biopsy (PRMB), its accuracy and safety, and subsequent changes to the treatment plan.

Material and methods: We retrospectively collected the clinical data of patients who had undergone PRMB. The diagnosis rate, pathological data, and complications were analysed. Potential predictors of a diagnostic PRMB were evaluated using logistic regression analysis. Changes to the treatment plan due to PRMB results were also analysed. Results: A total of 158 patients were included in this study. The univariate analysis showed that higher tumour diameter (OR = 1.223, 95% Cl: 1.018-1.468, p = 0.031) and number of biopsy cores ≥ 2 (OR = 6.125, 95% Cl: 2.006-18.703, p = 0.001) were significantly associated with diagnostic biopsy, and multivariate analysis results showed that higher tumour diameter (OR = 1.215, 95% Cl: 1.008-1.463, p = 0.041) was an independent predictor of diagnostic biopsy. A nomogram including tumour diameter and number of biopsy cores was constructed to predict diagnostic biopsy. Compared with postoperative pathology, the concordance between biopsy and postoperative pathology at identifying malignancies, histologic type, and histologic grade were 100% (47/47), 85.1% (40/47), and 54.1% (20/37), respectively. The treatment plans of 15 patients (9.5%) changed based on the PRMB results. Fourteen patients (8.9%) had minor complications (Clavien-Dindo classification < 2).

Conclusions: Our results suggest that tumour diameter was an independent predictor of diagnostic biopsy. Furthermore, PRMB can be accurately and safely performed and may guide clinical decision-making for patients with renal tumours.

Key words: renal mass biopsy, accuracy, safety, nomogram, treatment changes.

Introduction

The incidence of renal tumours worldwide is increasing annually. Currently, the annual incidence of malignant renal tumours in Western countries is increasing at a rate of 2% per year [1]. In 2019, approximately 7380 newly diagnosed cases and 14,770

deaths were reported in the United States [2]. Currently, diagnosing renal tumours relies mainly on imaging examinations such as ultrasonography (US), abdominal computed tomography (CT), and abdominal magnetic resonance imaging (MRI). However, imaging examinations have a limited capacity to recognise rare kidney tumours, and a pathological diagnosis

Address for correspondence

Liefu Ye, Department of Urolgy, Fujian Provincial Hospital, Fuzhou, China, e-mail: yeliefu@fjmu.edu.cn

¹Department of Urolgy, Fujian Provincial Hospital, Fuzhou, China

²Department of Pediatric Surgery, Women and Children's Hospital, School of Medicine, Xiamen University, Xiamen, China

³Department of Urolgy, Wuyishan Municipal Hospital, Wuyishan, China

cannot be obtained. With advancements in needle biopsy technology, clinicians are increasingly conducting percutaneous renal mass biopsies (PRMBs). This is especially true for specific cases, such as patients with small renal masses, patients who are not candidates for surgery and therefore must undergo minimally invasive treatment, and patients with suspected metastases. In addition, ablative therapies, such as cryoablation, radiofrequency ablation (RFA), and microwave therapy, have been gaining acceptance with growing evidence. PRMB is recommended when patients undergo ablation or active surveillance (AS). For this study, we retrospectively collected clinical information on patients who underwent imaging-guided PRMB at our hospital and evaluated the diagnosis rate, pathology reports, and complications. To provide guidance to clinicians performing PRMBs, the predictors of a diagnostic biopsy were further analysed and a nomogram was constructed. Furthermore, in this study, we analysed changes to the treatment plan based on PRMB results in detail.

Aim

This study aimed to evaluate the predictors of diagnostic imaging-guided PRMB, its accuracy and safety, and subsequent changes to the treatment plan.

Material and methods

Patient selection

For this study, we retrospectively collected the clinical data of patients who underwent PRMB at the Fujian Provincial Hospital between January 2012 and June 2022. The exclusion criteria were as follows: 1) patients with incomplete clinical data and 2) patients who had undergone previous surgical treatments for renal cancer and were found to have tumour recurrence.

Clinical data

The following clinical data were collected for each patient: sex, body mass index (BMI), age, renal tumour diameter, renal tumour side, exophytic appearance (yes/no), number of biopsy cores, tumour features (solid/cystic-solid), and length of biopsy specimen. Pathological information, including malignant vs. benign diagnosis, histologic type, and histologic grade, was also collected. We also collect-

ed data on complications, such as perirenal haematoma, sub-renal haematoma, haematuria, backache, pneumothorax, and needle tract seeding, after biopsy based on symptoms and imaging.

PRMB procedure

For PRMB procedures operated by an ultrasonographer (US guide) or a radiologist (CT guide), patients were placed in the lateral decubitus position according to the side of the patient's renal tumour, and the needle position and direction were guided by US or CT. An 18G lateral cutting through-type autobiopsy gun (BARD Company, New Jersey, USA) was used. After the biopsy, all patients were transferred to the ward for vital sign and coagulation marker monitoring and for a dynamic review of routine blood testing. The patients were required to stay in bed for 1–2 days and received symptomatic treatment for haemostasis and pain as necessary.

Grouping

Patients with biopsy pathology results that distinguished benign vs. malignant tumours were included in the diagnostic group. Those patients with biopsy pathology results that were unable to provide a benign vs. malignant tumour diagnosis were included in the non-diagnostic group.

Additionally, the patients whose treatment plans changed due to the biopsy pathology results were included in the change in treatment group. A change in treatment plan was defined as the addition or deletion of any of the following items in the preoperative treatment plan: surgery, radiotherapy and chemotherapy, targeted therapy, and ablation therapy as well as changes to the surgical plan, targeted therapy plan, or radiotherapy and chemotherapy plan. Patients whose treatment plans were not changed based on the biopsy pathology results from that which was formulated before the PRMB were included in the no change in treatment group.

Statistical analysis

SPSS (version 21.0; IBM Corp, Armonk, NY, USA) was used for all statistical analyses. Continuous variables were reported as mean \pm SD and/or median (interquartile range [IQR]) and analysed using the Mann-Whitney U or Kruskal-Wallis test, as applicable. Univariate and multivariate logistic regression models were conducted to determine the indepen-

dent association between the variables and the diagnostic pathological findings. All statistical tests were 2-tailed, and statistical significance was set at p < 0.05. The concordance rate with the surgical excision diagnosis was also calculated. The R program (version 4.2.1) was used for the nomogram.

Results

Clinical data

A total of 158 patients were included, of whom 115 were male. The median age was 63 years (IQR, 2–86 years). Treatments differed among the patients, including surgery (47 cases), radiofrequency ablation (62 cases), and conservative therapy or others (59 cases). A total of 149 patients underwent biopsy under ultrasound guidance, and 9 patients underwent biopsy under CT guidance (Table I). The diagnostic rate was 85.4% (135/158). There were 135 and 23 patients in the diagnostic and non-diagnostic groups, respectively.

Biopsy pathology results in the diagnostic group

The pathology results for the diagnostic group are presented in Table II. For 20 cases of renal cell carcinoma, further classification of the histologic type failed. A histologic grade was confirmed in 52 (94.5%) cases. Three cases could not be graded due to insufficient tissue. Forty-seven patients in the diagnostic group underwent surgery and were diagnosed histologically. With postoperative pathology as the gold standard, the concordance between biopsy and postoperative pathology at identifying malignancies, histologic type, and histologic grade was 100% (47/47), 85.1% (40/47), and 54.1% (20/37), respectively.

Factors associated with a diagnostic PRMB and nomogram

Table III shows the univariate and multivariate analyses of the diagnostic PRMB results. The univariate analysis showed that tumour diameter (p=0.031) and number of biopsy cores (≥ 2 vs. 1, there was no difference in the diagnostic performance between ≤ 3 and > 3 biopsy cores) (p=0.001) were significantly associated with a diagnostic biopsy, while greater diameter and larger number of biopsy cores (≥ 2 vs. 1) had p-values < 0.05 in the univariate anal-

ysis and were thus also included in the multivariate logistic regression analysis. The multivariate analysis results showed that the greater diameter (odds ratio [OR] = 1.215, 95% confidence interval [CI]: 1.008–1.463, p = 0.041) was an independent predictive factor for a diagnostic biopsy.

We also used the R package "rms" to produce a nomogram. The nomogram, which included tumour size (diameter) and number of biopsy cores, was constructed to predict a diagnostic biopsy (Figure 1).

Changes to the treatment plan after biopsy

Because the biopsy pathology results were not consistent with previous diagnoses based on imag-

Table I. Baseline patient and lesion characteristics

Overall (<i>n</i> = 158)
115 (72.8%)
43 (27.2%)
63 (52–73)
4.2 (2.4–7.4)
73 (46.2%)
85 (53.8%)
121 (76.6%)
37 (23.4%)
115 (72.8%)
43 (27.2%)
9 (5.7%)
149 (94.3%)
16 (10.1%)
40 (25.3%)
71 (44.9%)
24 (15.2%)
6 (3.8%)
1 (0.6%)
15 (15–20)

Data presented as median (IQR) or as number of cases (prevalence). IQR – interquartile range.

Table II. Pathology 13 of biopsy in the diagnostic group

Histological types $(n = 135)$	N (%)	Fuhrman grade ($n = 55$)	N (%)
Renal cell tumour:		I	30 (65.1)
Clear cell renal cell carcinoma	55 (40.7)	II	13 (23.2)
Papillary renal cell carcinoma	6 (4.4)	III	5 (4.7)
Chromophobe renal cell carcinoma	8 (5.9)	IV	4 (2.3)
Collecting duct carcinoma	4 (3.0)	Unable to grade	3 (4.7)
MiT family translocation renal cell carcinoma	1 (0.7)		
Renal cell carcinoma $lpha$	20 (14.8)		
Oncocytoma	3 (2.2)		
Nephroblastic tumours:			
Nephroblastoma	2 (1.5)		
Mesenchymal tumours:			
Angiomyolipoma	7 (5.2)		
Epithelioid angiomyolipoma	2 (1.5)		
Perivascular epithelioid cell tumour (PEComa)	1 (0.7)		
Myeloid sarcoma	1 (0.7)		
Others:			
Compensatory renal hypertrophy	1 (0.7)		
Specific inflammatory granuloma	3 (2.2)		
Diffuse large B-cell lymphoma	4 (3.0)		
Squamous cell carcinoma of renal pelvis	1 (0.7)		
Urothelial carcinoma of renal pelvis	2 (1.5)		
Metastatic tumours	2 (1.5)		
Other malignant tumours of the kidney	12 (8.9)		

Note: α : Unable to determine the type.

Table III. Univariate and multivariate analyses of factors associated with a diagnostic biopsy at the time of the initial renal tumour biopsy

Patients' characteristics	Univariate analysis		٨	Nultivariate analy	sis	
	OR	95% CI	<i>P</i> -value	OR	95% CI	<i>P</i> -value
BMI	0.878	0.760-1.013	0.075	0.950		
Gender	0.709	0.246-2.045	0.525			
Age [years] (per 1-year increase)	0.990	0.961–1.020	0.499			
Diameter [cm] (per 1-cm increase)	1.223	1.018–1.468	0.031	1.215	1.008-1.463	0.041
Side (right vs. left)	2.004	0.812-4.947	0.132			
Tumour features (solid vs. cystic-solid)	2.457	0.964–6.258	0.060			
Exophytic appearance, (yes vs. no)	2.378	0.945–5.925	0.063			
Biopsy needles:					0.460-2.964	0.745
Number of biopsy cores ≥ 2 vs. 1	6.125	2.006–18.703	0.001	1.167		
Number of biopsy cores > 3 vs. ≤ 3	1.719	0.612-4.830	0.304			
Specimen length [cm] (per 1-cm increase)	1.128	0.989–1.286	0.072	1.048		

Nagelkerke R²: 0.21.

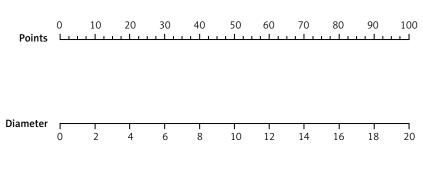



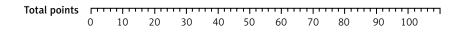



Table IV. Changes to the treatment plan based on PRMB results

Diagnosis before biopsy	Diagnosis after biopsy	Cases (n)
Renal cancer with lung and brain metastasis (imaging showed a single renal tumour and multiple nodules in the lung and brain)	Renal angiomyolipoma, combined with the results of cerebro- spinal fluid examination and other related tuberculosis ex- aminations, considering that the lung and brain nodules were infected with tuberculosis, and anti-tuberculosis treatment	1
Lymphoma (after nasopharyngeal carcinoma surgery, PET-CT showed increased metabolism in both kidneys and spleen)	Metastatic nasopharyngeal carcinoma tumour	1
Recurrence of breast cancer (after breast cancer surgery, imaging revealed multiple organ metastases in the armpit, neck, lung, liver, and kidney)	Primary malignant renal tumour	1
Malignant renal tumour (imaging results showed possible malignant tumours in the kidney)	Benign lesions; no surgical treatment was conducted	5
Malignant renal tumour (imaging results showed possible malignant tumours in the kidney)	Metastatic lung adenocarcinoma	1
Renal cell carcinoma (imaging results showed possible renal cell carcinoma)	Renal pelvic cancer. In the case of renal pelvic squamous cell carcinoma, the surgical treatment plan changed; in the case of urothelial carcinoma, the therapy changed from targeted therapy to chemotherapy	2
Lymphoma (imaging results showed a renal mass, likely lymphoma)	Myeloid sarcoma, and the chemotherapy regimen was changed	1
Lymphoma (imaging results showed a renal mass, likely lymphoma)	Biopsy showed renal cell carcinoma. In 1 case, the therapy changed from chemotherapy to targeted therapy, while in the other case, the treatment plan changed from chemotherapy to surgery	3

ing results, the treatment plans of 15 (9.5%) patients changed. Further details are provided in Table IV.

PRMB complications

Complications occurred in 14 (8.9%) patients. Among them, 6 patients with perirenal haematoma and 2 with subcapsular haematoma recovered without additional treatment. Post-procedure transient fever occurred in 1 patient, and gross haematuria occurred in 1 patient; however, the symptoms disappeared spontaneously without treatment for both these patients. One patient developed symptoms indicative of urinary tract infection (frequent urination and urgency) after the procedure, which was managed with oral antibiotics. Two patients experienced lumbago after the procedure, both of whom recovered after analgesic treatment (Table V).

The severity of complications was based on the Clavien-Dindo grading system. Fourteen cases were Clavien-Dindo grade 1, and 2 cases were Clavien-Dindo grade 2. There were no serious complications (Clavien-Dindo grade > 2), and no needle tract seeding was found after a median follow-up time of 37 months (IQR, 12–56 months).

Discussion

The detection rate of renal tumours has increased recently. Previously, the majority of renal tumours were believed to be malignant, and treatment was thus relatively radical. However, as the number of renal tumours detected have increased, many studies have found that benign tumours are not rare (20–30%) [3–5]. Although most malignant renal tumours can be identified by advanced imaging (e.g. CT, MRI), some renal malignancies cannot be differentiated because secondary changes, such as internal haemorrhage, necrosis, and cystic changes, occur less frequently. Additionally, some benign

renal tumours, such as fat-deficient renal hamartoma, metanephric adenoma, and eosinophilic adenoma, have findings on imaging that are similar to those of renal cell carcinoma. Bauman *et al.* reported that approximately 14.1% (129/916 cases) of benign renal tumours confirmed by postoperative pathology are misdiagnosed as malignant on imaging [6]. PRMB can not only compensate for these deficiencies in imaging techniques, but also help clinicians obtain pathological information in advance to guide treatment, and thus it is gradually being accepted and used clinically.

With the advancement of biopsy equipment and technology, current studies have revealed that the first-time biopsy diagnosis rate is approximately 84.6-92.3% [4, 7-13]. In this study, the first-time biopsy diagnosis rate was 85.4%. In the non-diagnostic group, normal tissue may have been biopsied, or the amount of tissue may have been insufficient for pathological diagnosis. For renal tumours that cannot be diagnosed by first-time biopsy, a second biopsy can be performed, and the diagnosis rate of the second-time biopsy is approximately 80–100% [4, 7, 12, 14]. Currently, a few studies have analysed the predictors of a diagnostic biopsy and have reached different conclusions. A study by Jeon et al. on 393 diagnostic biopsies and 49 non-diagnostic biopsies found that small tumour size, cystic nature, and biopsy during the initial years of the study were independent predictors of a non-diagnostic biopsy [7]. Richard et al. concluded that larger tumour size and an exophytic location were factors associated with a diagnostic biopsy [4].

Posielski's research suggests that cystic features, hypo-enhancement on imaging, a smaller mass diameter, and a longer skin-to-tumour distance increase the risk of non-diagnostic findings [15]. In this study, the univariate analysis showed that higher tumour diameter and number of biopsy cores

Table V. Adverse events reported after renal tumour biopsy

Type (n = 14)	N (%)	Complication classification $(n = 10)$	N (%)
Perirenal haematoma	6 (42.9)	Clavien–Dindo grade I	12 (85.7)
Subcapsular hematoma	2 (14.3)	Clavien–Dindo grade II	2 (14.3)
Fever	1 (7.1)	Clavien–Dindo grade III	0 (0)
Self-limited haematuria	2 (14.3)	Clavien–Dindo grade IV	0 (0)
Urinary tract infections	1 (7.1)		
Significant low back pain	2 (14.3)		

 \geq 2 (there was no difference in the diagnostic performance between \leq 3 and > 3 biopsy cores) were significantly associated with a diagnostic biopsy, and the multivariate analysis showed that greater tumour diameter was an independent factor associated with a diagnostic biopsy. Furthermore, we produced nomograms to predict the diagnostic biopsy for the first time.

As an invasive method of diagnosis, PRMB can provide important information for clinical decision-making, such as distinguishing a benign vs. malignant lesion, histopathologic type, and renal cancer grade. Current studies show that the concordance between biopsy and postoperative pathology at differentiating benign from malignant renal masses is approximately 97.1-100% [7, 8, 12, 14, 16], and the concordance between biopsy and postoperative pathology of diagnosing the renal tumour type is approximately 91-98% [4, 7, 14, 16, 17], both of which are quite high. However, the concordance between biopsy and postoperative pathology of grade diagnosis is unsatisfactory, at approximately 46-69% [4, 7, 12, 14, 18]. A meta-analysis by Marconi et al. found that the sensitivity and specificity of diagnostic PRMB were 99.1% and 99.7%, respectively; in addition, good (k = 0.683) and fair (k = 0.34) agreement were observed between histologic subtype and Fuhrman grade on PRMB and surgical specimens, respectively [13]. In this study, 47 patients in the diagnosis group underwent surgery, and, with postoperative pathology as the gold standard, the concordance between biopsy and postoperative pathology at differentiating benign and malignant lesions, typing, and grading were 100%, 85.1%, and 54.1%, respectively.

In recent years, in addition to traditional surgical treatments (e.g. open and laparoscopic radical nephrectomy, partial nephrectomy), various minimally invasive treatment options have gradually been adopted for early renal tumours, such as cryoablation, RFA, and microwave ablation. AS for renal masses has become an acceptable initial management option, especially for patients with small tumours (< 2 cm) and elderly patients (> 75 years old) or those with various comorbidities [19]. AS is an appealing treatment option for elderly patients with small renal masses (SRMs) because it eliminates the risks associated with primary interventions without compromising survival outcomes [20, 21]. For some renal tumours with smaller diameters, it is relatively difficult

to use imaging alone to distinguish benign from malignant cases. However, if pathological information can be obtained through PRMB, the treatment plan can be altered accordingly. In this study, 15 (9.5%) patients had their treatment plans changed based on the biopsy pathology results, which were different from the imaging diagnosis results (Table IV). Some recent studies suggest that PRMB results can lead to some changes in the treatment plan. In a study conducted by Richard et al., the authors assumed that a benign renal tumour diagnosis on biopsy always resulted in treatment plan changes; thus, the proportion of patients with changes in their treatment plans was reported at 26% [4]. Azawi et al. reported that treatment plans changed in 35% of patients with benign findings or those with non-renal cell cancers on biopsy [22]. We do not agree with these previous studies. Rather, we believe that not all benign tumours are exempt from surgery, and each case with changes to the treatment plan should be analysed separately, as was done in the current study (Table IV). For renal tumours, not only can pathology results be obtained through PRMB, but also the punctured tissue can be used for genetic examinations so that the pathological results and biological characteristics can be used to formulate personalised and specific treatment plans.

Common complications of PRMB include renal haemorrhage, peripheral renal haemorrhage, postoperative pain, haematuria, pneumothorax, needle tract seeding, and puncture site infection. With advancements in imaging technology and the application of automatic biopsy guns, the incidence of these complications has significantly reduced. Bleeding in the kidney and surrounding tissue accounts for 75% of all complications, with an incidence of 2.1-7.6%, most of which can be managed with conservative treatment, while a few may require interventional therapy. However, other serious complications such as persistent haematuria, massive retroperitoneal bleeding, and arteriovenous fistulas are rare [8, 15, 23, 24]. In this study, 8.9% patients developed postoperative complications, mainly perirenal haematomas (42.9%). Serious complications (Clavien–Dindo classification > grade 2) in the postoperative period were not observed, and no needle tract seeding was observed in the follow-up. It is worth noting that needle tract seeding is a serious complication, and although the incidence is extremely low, cases are reported periodically [25–27]. Based on our research results and relevant recent literature, PRMB is a relatively safe method of diagnosing renal tumours.

This study had several limitations. First, some patients underwent ultrasound-guided RFA after PRMB rather than surgery, resulting in a few patients with postoperative pathology. Therefore, our conclusions regarding the diagnostic accuracy of typing and grading should be interpreted with caution. However, our findings are consistent with those of previous studies [4, 7, 14, 18]. This single-centre retrospective study was less convincing than a prospective randomised controlled trial and the surgeon's experience may also limit the generalisability of findings.

Conclusions

Our study indicated that imaging-guided PRMB is safe and has high diagnostic accuracy, and the tumour diameter is independent predictor of a diagnostic biopsy. PRMB could be used as a supplement to imaging techniques, and it may be particularly useful for inconspicuous and rare types of lesions. Although our results are satisfactory, more data are needed to draw more conclusions.

Ethics approval and consent to participate

The authors indicate this study was in accordance with the ethical standards of the World Medical Association (Declaration of Helsinki), and the study received permission from the Ethics Committee of Fujian Provincial Hospital (K2021-08-010). This study was a retrospective study. The data are anonymous, and the requirement for informed consent was therefore waived.

Acknowledgments

Songmao Chen, Yuandong Chen and Jianwei Li are co-first authors, they contributed equally to this work.

We would like to thank Editage (www.editage.cn) for English language editing.

This study was funded by a Startup Fund For scientific research of Fujian Medical University (Grant number: 2019QH1176), Fujian Health Science and Technology project youth research project (Grant number: 2022QNA005).

Conflict of interest

The authors declare no conflict of interest.

References

- 1. Capitanio U, Bensalah K, Bex A, et al. Epidemiology of renal cell carcinoma. Eur Urol 2019; 75: 74-84.
- 2. Siegel RL, Miller KD, Jemal A. Cancer statistics, 2019. CA Cancer J Clin 2019; 69: 7-34.
- 3. Frank I, Blute ML, Cheville JC, et al. Solid renal tumors: an analysis of pathological features related to tumor size. J Urol 2003; 170: 2217-20.
- 4. Richard PO, Jewett MA, Bhatt JR, et al. Renal tumor biopsy for small renal masses: a single-center 13-year experience. Eur Urol 2015; 68: 1007-13.
- Schachter LR, Cookson MS, Chang SS, et al. Second prize: frequency of benign renal cortical tumors and histologic subtypes based on size in a contemporary series: what to tell our patients. J Endourol 2007; 21 819-23.
- Bauman TM, Potretzke AM, Wright AJ, et al. Partial nephrectomy for presumed renal-cell carcinoma: incidence, predictors, and perioperative outcomes of benign lesions. J Endourol 2017; 31: 412-7.
- Jeon HG, Seo SI, Jeong BC, et al. Percutaneous kidney biopsy for a small renal mass: a critical appraisal of results. J Urol 2016; 195: 568-73.
- Alle N, Tan N, Huss J, et al. Percutaneous image-guided core biopsy of solid renal masses: analysis of safety, efficacy, pathologic interpretation, and clinical significance. Abdom Radiol (NY) 2018; 43: 1813-9.
- Cooper S, Flood TA, Khodary ME, et al. Diagnostic yield and complication rate in percutaneous needle biopsy of renal hilar masses with comparison with renal cortical mass biopsies in a cohort of 195 patients. AJR Am J Roentgenol 2019; 212: 570-5.
- Dave CN, Seifman B, Chennamsetty A, et al. Office-based ultrasound-guided renal core biopsy is safe and efficacious in the management of small renal masses. Urology 2017; 102: 26-30.
- 11. Bernhard JC, Bigot P, Pignot G, et al. The accuracy of renal tumor biopsy: analysis from a national prospective study. World J Urol 2015; 33: 1205-11.
- 12. Richard PO, Jewett MA, Tanguay S, et al. Safety, reliability and accuracy of small renal tumour biopsies: results from a multi-institution registry. BJU Int 2017; 119: 543-9.
- 13. Marconi L, Dabestani S, Lam TB, et al. Systematic review and meta-analysis of diagnostic accuracy of percutaneous renal tumour biopsy. Eur Urol 2016; 69: 660-73.
- 14. Menogue SR, O'Brien BA, Brown AL, Cohen RJ. Percutaneous core biopsy of small renal mass lesions: a diagnostic tool to better stratify patients for surgical intervention. BJU Int 2013; 111: E146-51.
- Posielski NM, Bui A, Wells SA, et al. Risk factors for complications and nondiagnostic results following 1,155 consecutive percutaneous core renal mass biopsies. J Urol 2019; 201: 1080-7.
- 16. Wang X, Lv Y, Xu Z, et al. Accuracy and safety of ultrasound-guided percutaneous needle core biopsy of renal mass-

- es: a single center experience in China. Medicine (Baltimore) 2018; 97: e0178.
- 17. Schmidbauer J, Remzi M, Memarsadeghi M, et al. Diagnostic accuracy of computed tomography-guided percutaneous biopsy of renal masses. Eur Urol 2008; 53: 1003-11.
- Lebret T, Poulain JE, Molinie V, et al. Percutaneous core biopsy for renal masses: indications, accuracy and results. J Urol 2007; 178: 1184-8.
- 19. Mir MC, Capitanio U, Bertolo R, et al. Role of active surveillance for localized small renal masses. Eur Urol Oncol 2018; 1: 177-87.
- 20. Menon AR, Hussein AA, Attwood KM, et al. Active surveillance for risk stratification of all small renal masses lacking predefined clinical criteria for intervention. J Urol 2021; 206: 229-39.
- Marchioni M, Cheaib JG, Takagi T, et al. Active surveillance for small renal masses in elderly patients does not increase overall mortality rates compared to primary intervention: a propensity score weighted analysis. Minerva Urol Nephrol 2021; 73: 781-8.
- 22. Azawi NH, Tolouee SA, Madsen M, et al. Core needle biopsy clarify the histology of the small renal masses and may prevent overtreatment. Int Urol Nephrol 2018; 50: 1205-9.
- 23. Amaral BS, Macek P, Arora A, et al. Renal tumor biopsy: rationale to avoid surgery in small renal masses. Curr Urol Rep 2021; 22: 46
- 24. Tolouee SA, Madsen M, Berg KD, et al. Renal tumor biopsies are associated with a low complication rate. Scand J Urol 2018; 52: 407-10
- 25. Soares D, Ahmadi N, Crainic O, Boulas J. Papillary renal cell carcinoma seeding along a percutaneous biopsy tract. Case Rep Urol 2015; 2015: 925254.
- 26. Mullins JK, Rodriguez R. Renal cell carcinoma seeding of a percutaneous biopsy tract. Can Urol Assoc J 2013; 7: E176-9.
- 27. Macklin PS, Sullivan ME, Tapping CR, et al. tumour seeding in the tract of percutaneous renal tumour biopsy: a report on seven cases from a UK Tertiary Referral Centre. Eur Urol 2019; 75: 861-7.

Received: 15.11.2023, **accepted:** 24.01.2024. **Online publication:** 14.02.2024.